

Patient Name	Mrs. RAVINA	Client Name	Swastik Path Lab,	Specimen Received	26/12/2017
Age/Sex	23/F		Badshahpur	Specimen Type	Tissue
Patient ID	011712260113	Client Code	MolQ1512P	Collection Date	26/12/2017
Specimen ID	MOLQ/B-1041/17	Ref. Doctor		Report Date	30/12/2017

SURGICAL PATHOLOGY REPORT

Fibroma , Ovarian cyst.

DIAGNOSIS

FIBROMA.

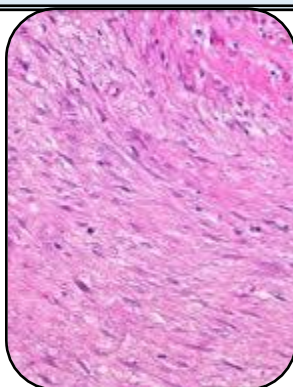

SPECIMEN:

Ovarian cyst.

GROSS:

- 1) Received 8x6cm long ovary with tube.
- 2) Cut section show yellowish tissue well and capsulated.

Microscopy

- 1) Section examined shows fibrocollagenous tissue having small round to oval nucleus.
- 2) No granuloma and no malignant cell seen.

Note : All biopsy specimen will be stored for 15 (fifteen)days, block and slides for 5(five) years only from the time of receipt at the laboratory. No request ,for any of the above ,will be entertained after the due date.

Reference

- i) Rosai and Ackerman's Surgical Pathology.
- ii) Modern Surgical Pathology.

Gulshan Yadav, MD
Consultant Pathologist