

<b>Patient Name</b>	Mr. GAURAV	<b>Client Name</b>	Star Hospital	<b>Specimen Received</b>	23/12/2017
<b>Age/Sex</b>	30/M	<b>Client Code</b>	MolQ1255CM	<b>Specimen Type</b>	Tissue
<b>Patient ID</b>	011712230189	<b>Ref. Doctor</b>		<b>Collection Date</b>	23/12/2017
<b>Specimen ID</b>	MOLQ/B-1034/17			<b>Report Date</b>	30/12/2017

## SURGICAL PATHOLOGY REPORT

**Benign hyperkeratotic lesion , Scapular region.**

### DIAGNOSIS

**BENIGN HYPERKERATOTIC LESION.**



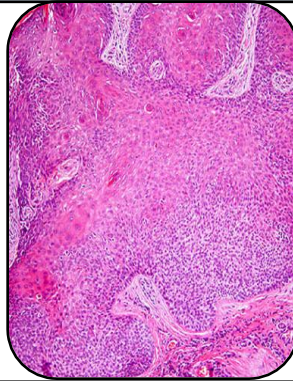

#### SPECIMEN:

Scapular region.

#### GROSS:

1) Received multiple greyish white tissue piece.

#### Microscopy

- 1) Section examined shows Squamous lining epithelium having round nucleus with hyperkeratosis, fibrocollagenous tissue, mature adipose cell.
- 2) No malignant and no granuloma seen.

**Note :** All biopsy specimen will be stored for 15 (fifteen) days, block and slides for 5 (five) years only from the time of receipt at the laboratory. No request ,for any of the above ,will be entertained after the due date.

#### Reference

- i) Rosai and Ackerman's Surgical Pathology.
- ii) Modern Surgical Pathology.

**Gulshan Yadav, MD**  
Consultant Pathologist