

Patient Name	Mrs. KANTA	Client Name	Noble Diagnostic, Rohtak	Specimen Received	11/12/2017
Age/Sex	35/F	Client Code	MolQ1690CM	Specimen Type	Tissue
Patient ID	011712110195	Ref. Doctor		Collection Date	11/12/2017
Specimen ID	MOLQ/B-984/17			Report Date	29/12/2017

SURGICAL PATHOLOGY REPORT

Lipoma.

DIAGNOSIS

Lipoma.

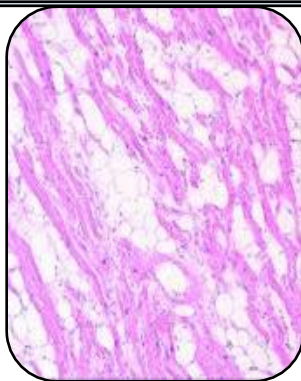

SPECIMEN:

Lipoma.

GROSS:

1) Received 5x3cm greyish white tissue piece.

Microscopy

- 1) Section examined shows mature adipose cell and fibrocollagenous tissue.
- 2) No malignant and no granuloma seen.

Note : All biopsy specimen will be stored for 15 (fifteen)days, block and slides for 5(five) years only from the time of receipt at the laboratory. No request ,for any of the above ,will be entertained after the due date.

Reference

- i) Rosai and Ackerman's Surgical Pathology.
- ii) Modern Surgical Pathology.

Gulshan Yadav, MD
Consultant Pathologist