

Patient Name	Mrs. ANITA	Client Name	Noble Diagnostic, Rohtak	Specimen Received	19/12/2017
Age/Sex	53/F	Client Code	MolQ1690CM	Specimen Type	Tissue
Patient ID	011712170171	Ref. Doctor		Collection Date	19/12/2017
Specimen ID	MOLQ/B-1009/17			Report Date	27/12/2017

SURGICAL PATHOLOGY REPORT

Benign hyperkeratotic lesion , Hand swelling.

DIAGNOSIS

BENIGN HYPERKERATOTIC LESION.

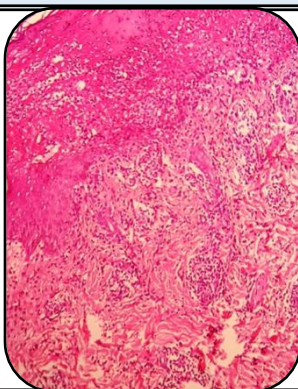

SPECIMEN:

Hand swelling.

GROSS:

- Received 3 tissue pieces 1x1cm and 3x2cm greyish white tissue piece.

Microscopy

- Section examined shows keratin with fibrocollagenous tissue, blood vessels.
- No granuloma seen.

Note : All biopsy specimen will be stored for 15 (fifteen) days, block and slides for 5 (five) years only from the time of receipt at the laboratory. No request ,for any of the above ,will be entertained after the due date.

Reference

- Rosai and Ackerman's Surgical Pathology.
- Modern Surgical Pathology.

Gulshan Yadav, MD
Consultant Pathologist