

Patient Name	Mrs. DHARAMWATI	Client Name	Ektaa Hospital	Specimen Received	19/12/2017
Age/Sex	58/F	Client Code	MolQ1324P	Specimen Type	Tissue
Patient ID	011712200082	Ref. Doctor		Collection Date	19/12/2017
Specimen ID	MOLQ/B-1021/17			Report Date	23/12/2017

SURGICAL PATHOLOGY REPORT

Simple hyperplasia without atypia , Uterus with cervix.

DIAGNOSIS

SIMPLE HYPERPLASIA WITHOUT ATYPIA.

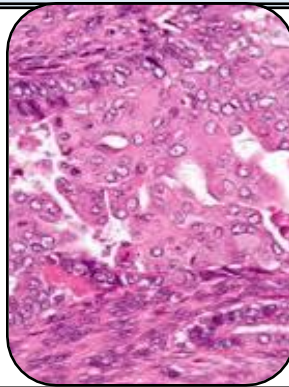

SPECIMEN:

Uterus with cervix.

GROSS:

1) Received 11x4.2cm long uterus with cervix.

Microscopy

- 1) Section examined shows dilated endometrial glands.
- 2) Myometrium show muscle bundle.
- 3) Cervix show mononuclear inflammatory cell.

Note : All biopsy specimen will be stored for 15 (fifteen)days, block and slides for 5(five) years only from the time of receipt at the laboratory. No request ,for any of the above ,will be entertained after the due date.

Reference

- i) Rosai and Ackerman's Surgical Pathology.
- ii) Modern Surgical Pathology.

Gulshan Yadav, MD
Consultant Pathologist