

Patient Name	Mr. RAMBIR	Client Name	Noble Diagnostic	Specimen Received	17/12/2017
Age/Sex	32/M	Client Code	MolQ1690CM	Specimen Type	Tissue
Patient ID	011712170172			Collection Date	17/12/2017
Specimen ID	MOLQ/B-1010/17	Ref. Doctor		Report Date	23/12/2017

SURGICAL PATHOLOGY REPORT

Acute appendicitis , Appendix.

DIAGNOSIS

ACUTE APPENDICITIS.

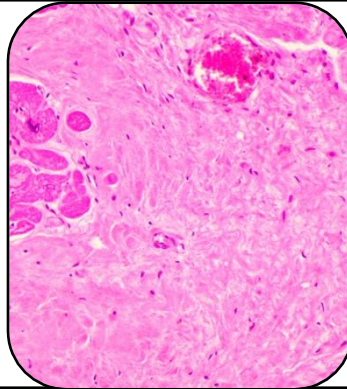

SPECIMEN

Appendix.

GROSS

- 1) Received autolyzed tissue 6x1.2cm greyish white tissue piece.

Microscopy

- 1) Section examined shows lymphoid follicles with ulcerative mucosa.
- 2) Deeper tissue show inflammatory tissue.

Note : All biopsy specimen will be stored for 15 (fifteen) days, block and slides for 5 (five) years only from the time of receipt at the laboratory. No request, for any of the above, will be entertained after the due date.

Reference

- i) Rosai and Ackerman's Surgical Pathology.
- ii) Modern Surgical Pathology.

Gulshan Yadav, MD
Consultant Pathologist