

Patient Name	Mrs. MANORAMA	Client Name	Chiranjeev Path Lab	Specimen Received	16/12/2017
Age/Sex	43/F	Client Code	MOLQ1019P	Specimen Type	Tissue
Patient ID	011712170092	Ref. Doctor		Collection Date	16/12/2017
Specimen ID	MOLQ/B-1006/17			Report Date	23/12/2017

SURGICAL PATHOLOGY REPORT

Infected sebaceous cyst , Infected sebaceous cyst.

DIAGNOSIS

INFECTED SEBACEOUS CYST.

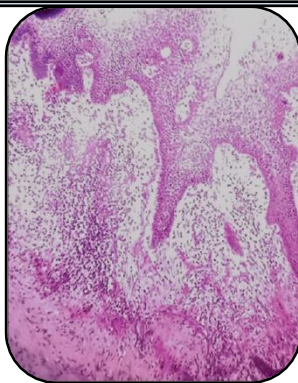

SPECIMEN:

Infected sebaceous cyst.

GROSS:

1) Received 1x1cm greyish white tissue piece.

Microscopy

- 1) Section examined shows fibrocollagenous tissue, squamous lining epithelium, mature adipose cell, eosinophilic material with inflammatory cell.
- 2) No malignant and no granuloma seen.

Note : All biopsy specimen will be stored for 15 (fifteen)days, block and slides for 5(five) years only from the time of receipt at the laboratory. No request ,for any of the above ,will be entertained after the due date.

Reference

- i) Rosai and Ackerman's Surgical Pathology.
- ii) Modern Surgical Pathology.

Gulshan Yadav, MD
Consultant Pathologist