

Patient Name	Mrs. SHANTI DEVI	Client Name	Civil Hospital-P	Specimen Received	16/12/2017
Age/Sex	50/F	Client Code	MolQ1681P	Specimen Type	Tissue
Patient ID	011712160159	Ref. Doctor		Collection Date	16/12/2017
Specimen ID	MOLQ/B-1000/17			Report Date	23/12/2017

SURGICAL PATHOLOGY REPORT

Leiomyoma , Uterus with cervix.

DIAGNOSIS

LEIOMYOMA.

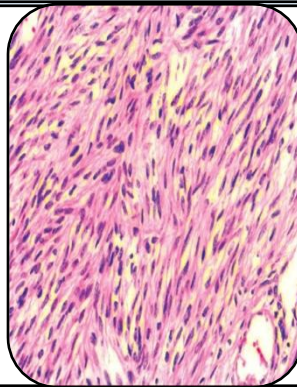

SPECIMEN:

Uterus with cervix.

GROSS:

- 1) Received 9x10cm long uterus with cervix with bilateral adnexa.
- 2) Cut section show multiple fibroids 5x5cm and 3x4cm.
- 3) Ovary size 2x2cm and 3x2cm.

Microscopy

- 1) Section examined shows small endometrial gland in proliferative phase.
- 2) Myometrium show muscle bundle.
- 3) Cervix show mononuclear inflammatory cell.
- 4) Fibroid show interlacing muscle bundle.
- 5) Ovary and tube unremarkable.
- 6) Other ovary and tube unremarkable.

Note : All biopsy specimen will be stored for 15 (fifteen)days, block and slides for 5(five) years only from the time of receipt at the laboratory. No request ,for any of the above ,will be entertained after the due date.

Reference

- i) Rosai and Ackerman's Surgical Pathology.
- ii) Modern Surgical Pathology.

Gulshan Yadav, MD
Consultant Pathologist