

Patient Name	Mr. VIRENDER	Client Name	Kutumbh Diagnostic	Specimen Received	14/12/2017
Age/Sex	52/F	Center		Specimen Type	Tissue
Patient ID	011712140019	Client Code	MolQ1379CM	Collection Date	14/12/2017
Specimen ID	MOLQ/B-992/17	Ref. Doctor		Report Date	23/12/2017

SURGICAL PATHOLOGY REPORT

Infective lesion , Carbauncle Back.

DIAGNOSIS

INFECTIVE LESION.

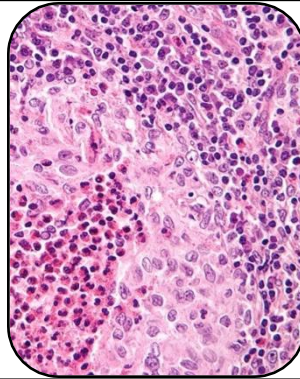

SPECIMEN:

Carbauncle Back.

GROSS:

1) Received 4x2cm greyish white tissue piece.

Microscopy

1) Section examined shows fibrocollagenous tissue, blood vessel with inflammatory cell (polymorph, lymphocyte and pus cell)

Note : All biopsy specimen will be stored for 15 (fifteen)days, block and slides for 5(five) years only from the time of receipt at the laboratory. No request ,for any of the above ,will be entertained after the due date.

Reference

- i) Rosai and Ackerman's Surgical Pathology.
- ii) Modern Surgical Pathology.

Gulshan Yadav, MD
Consultant Pathologist