Patient Name	Mrs. JYOTI W/O ARVIND	<b>Client Name</b>	Health Medicos, Rohtak	Specimen Received	17/12/2017
Age/Sex	28/F			Specimen Type	Tissue
Patient ID	011712170168	Client Code	MOLQ1394CM	<b>Collection Date</b>	17/12/2017
Specimen ID	MOLQ/B-1007/17	Ref. Doctor		Report Date	21/12/2017

# **SURGICAL PATHOLOGY REPORT**

# Proliferative phase, Endometrial biopsy.

# **DIAGNOSIS**

PROLIFERATIVE PHASE.

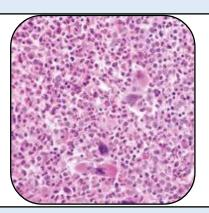

#### **SPECIMEN**

Endometrial biopsy.

#### **GROSS**

1) Received multiple greyish white tissue piece.

### Microscopy

- 1) Section examined shows small endometrial glands having cuboidal lining epithelium with round to oval nucleus.
- 2) Stroma show mononuclear inflammatory cell.
- 3) No granuloma and no malignant cell seen.
- 4) AFB I:- AFB not seen.

**Note :** All biopsy specimen will be stored for 15 (fifteen)days, block and slides for 5(five) years only from the time of receipt at the laboratory. No request ,for any of the above ,will be entertained after the due date.

### Reference

- i) Rosai and Ackerman's Surgical Pathology.
- ii) Modern Surgical Pathology.

Report generated at MolQ Laboratory, Gurgaon

Gulshan Yadav, MD Consultant Pathologist