

Patient Name	Mrs. SAVITA	Client Name	Apex Citi Hospital	Specimen Received	13/12/2017
Age/Sex	22/F	Client Code	MolQ1580P	Specimen Type	TISSUE
Patient ID	011712110181	Ref. Doctor		Collection Date	13/12/2017
Specimen ID	MOLQ/B-987/17			Report Date	18/12/2017

SURGICAL PATHOLOGY REPORT

Urethra.

DIAGNOSIS

SUGGESTIVE OF BENIGN HYPERKERATOTIC LESION (VIRAL ETIOLOGY).



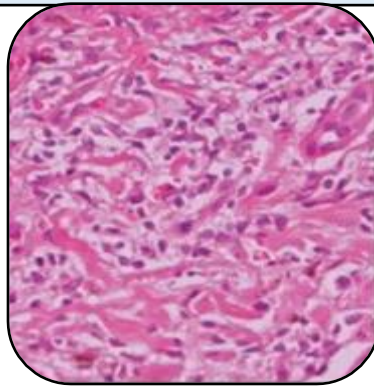

SPECIMEN

Urethra

GROSS

1. Received 3x4cm greyish white tissue piece.

Microscopy

- 1) Section examined shows Squamous lining epithelial with hyperkeratosis and Parakeratosis.
- 2) Section also shows round to oval nucleus.
- 3) Deeper tissue show fibrocollagenous cell and blood vessel with inflammatory cells.
- 4) No granuloma and no malignant cell seen.

Note : All biopsy specimen will be stored for 15 (fifteen)days, block and slides for 5(five) years only from the time of receipt at the laboratory. No request ,for any of the above ,will be entertained after the due date.

Reference

- i) Rosai and Ackerman's Surgical Pathology.
- ii) Modern Surgical Pathology.

Gulshan Yadav, MD
Consultant Pathologist