

Patient Name	Mr. PRADEEP	Client Name	Navjeevan Hospital (Rohtak)	Specimen Received	10/12/2017
Age/Sex	19/M	Client Code	MOLQ 1297CM	Specimen Type	Tissue
Patient ID	011712100158	Ref. Doctor		Collection Date	10/12/2017
Specimen ID	MOLQ/B-982/17			Report Date	16/12/2017

SURGICAL PATHOLOGY REPORT

Non specific inflammation , Sinus tract.

DIAGNOSIS

NON SPECIFIC INFLAMMATION

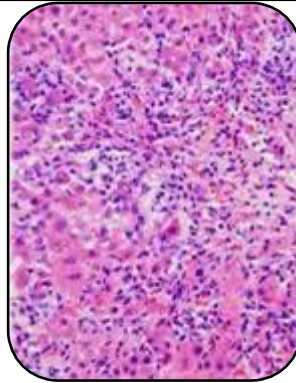

SPECIMEN

Sinus tract.

GROSS

1) Received 1x2cm yellowish tissue piece.

Microscopy

- 1) Section examined shows fibrocollagenous tissue, mature adipose cell and inflammatory cell.
- 2) No granuloma and no malignant cells seen.

Note : All biopsy specimen will be stored for 15 (fifteen)days, block and slides for 5(five) years only from the time of receipt at the laboratory. No request ,for any of the above ,will be entertained after the due date.

Reference

- i) Rosai and Ackerman's Surgical Pathology.
- ii) Modern Surgical Pathology.

Gulshan Yadav, MD
Consultant Pathologist