

<b>Patient Name</b>	Mr. AKSHAY	<b>Client Name</b>	Yadav Lab-B	<b>Specimen Received</b>	09/12/2017
<b>Age/Sex</b>	47/M			<b>Specimen Type</b>	Tissue
<b>Patient ID</b>	011712090112	<b>Client Code</b>	MOLQ1095CM	<b>Collection Date</b>	09/12/2017
<b>Specimen ID</b>	MOLQ/B-980/17	<b>Ref. Doctor</b>		<b>Report Date</b>	16/12/2017

## SURGICAL PATHOLOGY REPORT

### Sebaceous cyst , Swelling Back

#### DIAGNOSIS

#### SEBACEOUS CYST

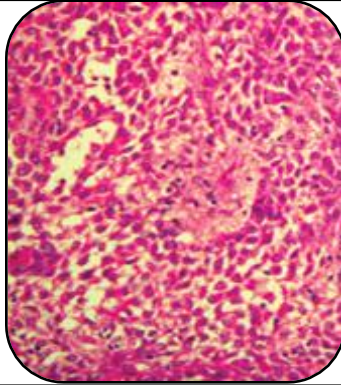

#### SPECIMEN

Swelling Back

#### GROSS

- 1) Received 2x3.1cm greyish white tissue piece.
- 2) Cut section show cheese material.

#### Microscopy

- 1) Section examined shows Squamous epithelial lining fibrocollagenous tissue, mature adipose cell and keratin.
- 2) No malignant and no granuloma seen.

**Note :** All biopsy specimen will be stored for 15 (fifteen)days, block and slides for 5(five) years only from the time of receipt at the laboratory. No request ,for any of the above ,will be entertained after the due date.

#### Reference

- i) Rosai and Ackerman's Surgical Pathology.
- ii) Modern Surgical Pathology.

**Gulshan Yadav, MD**  
Consultant Pathologist