

Patient Name	Miss. BABITA	Client Name	Ektaa Hospital	Specimen Received	05/12/2017
Age/Sex	22/F	Client Code	MolQ1324P	Specimen Type	Tissue
Patient ID	011712050087	Ref. Doctor		Collection Date	05/12/2017
Specimen ID	MOLQ/B-970/17			Report Date	12/12/2017

SURGICAL PATHOLOGY REPORT

Epidermal cyst , Lump back

DIAGNOSIS

EPIDERMAL CYST

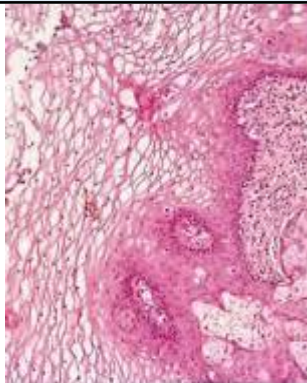

SPECIMEN

Lump back

GROSS

- 1) Received 1x2cm greyish white tissue piece.

Microscopy

- 1) Section examined shows Squamous lining epithelium with keratin flakes , fibrocollagenous tissue and blood vessel..
- 2) No malignant and no granuloma seen.

Note : All biopsy specimen will be stored for 15 (fifteen)days, block and slides for 5(five) years only from the time of receipt at the laboratory. No request ,for any of the above ,will be entertained after the due date.

Reference

- i) Rosai and Ackerman's Surgical Pathology.
- ii) Modern Surgical Pathology.

Gulshan Yadav, MD
Consultant Pathologist