

Patient Name	Mr. RIPUDAMAN SINGH	Client Name	Ubuntu Health Solutions	Specimen Received	01/12/2017
Age/Sex	52/M		Pvt. Ltd.	Specimen Type	BLOCK
Patient ID	011712010190	Client Code	MolQ1517CM	Collection Date	01/12/2017
Specimen ID	MOLQ/B/02/12/17	Ref. Doctor		Report Date	10/12/2017

SURGICAL PATHOLOGY REPORT

DIAGNOSIS

SUGGESTIVE OF GIST.

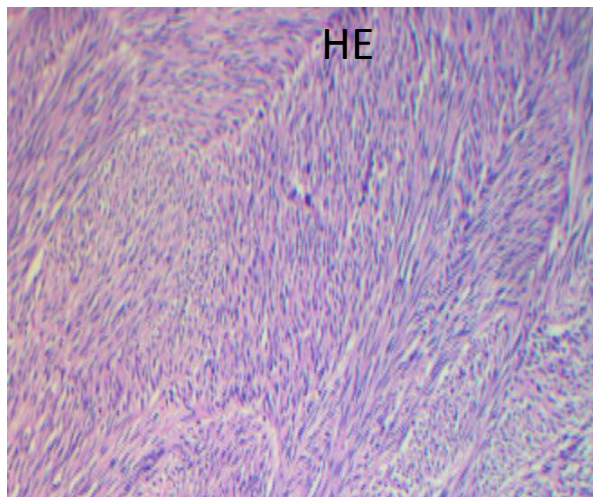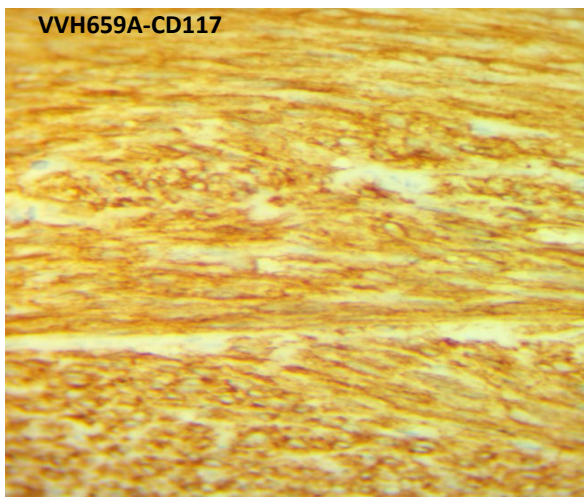

SPECIMEN

BLOCK -VVH659A

Microscopy

1. IHC Marker CD117 - Positive

Interpretation:

A positive result indicates tumor expression of CD117/KIT.

Scoring: Staining percentages >5% were considered positive

Note : All biopsy specimen will be stored for 15 (fifteen)days, block and slides for 5(five) years only from the time of receipt at the laboratory. No request ,for any of the above ,will be entertained after the due date.

Reference

- i) Rosai and Ackerman's Surgical Pathology.
- ii) Modern Surgical Pathology.

Gulshan Yadav, MD
Consultant Pathologist