

Patient Name	Mr. SATISH	Client Name	Ritesh Path Lab	Specimen Received	02/12/2017
Age/Sex	22/M	Client Code	MOLQ1165CW	Specimen Type	Tissue
Patient ID	011711250136	Ref. Doctor		Collection Date	02/12/2017
Specimen ID	MOLQ/B-954/17			Report Date	10/12/2017

SURGICAL PATHOLOGY REPORT

Granulation tissue , Biopsy of skin

DIAGNOSIS

GRANULATION TISSUE.

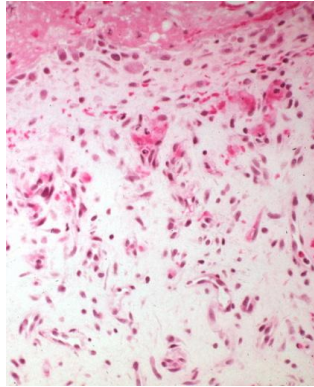

SPECIMEN:
Biopsy of skin.

GROSS :
1) Received 0.5x0.5cm greyish white tissue piece.

Microscopy

- 1) Section examined shows fibrocollagenous tissue, blood vessel, inflammatory cell.
- 2) No malignant and no granuloma seen.

Note : All biopsy specimen will be stored for 15 (fifteen)days, block and slides for 5(five) years only from the time of receipt at the laboratory. No request ,for any of the above ,will be entertained after the due date.

Reference

- i) Rosai and Ackerman's Surgical Pathology.
- ii) Modern Surgical Pathology.

Gulshan Yadav, MD
Consultant Pathologist