

Patient Name	Mr. PRAYAG PANDEY	Client Name	Apex Citi Hospital	Specimen Received	04/12/2017
Age/Sex	38/M			Specimen Type	Tissue
Patient ID	011712040152	Client Code	MolQ1580P	Collection Date	04/12/2017
Specimen ID	MOLQ/B-965/17	Ref. Doctor		Report Date	09/12/2017

SURGICAL PATHOLOGY REPORT

Non specific inflammation , Fistula

DIAGNOSIS

NON SPECIFIC INFLAMMATION

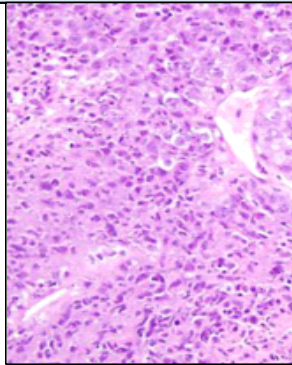

SPECIMEN

Fistula.

GROSS

1) Received 1x1cm greyish white tissue piece.

Microscopy

1) Section examined shows Squamous lining epithelial with fibrocollagenous tissue in dermis, blood vessel and inflammatory cell.

Note : All biopsy specimen will be stored for 15 (fifteen)days, block and slides for 5(five) years only from the time of receipt at the laboratory. No request ,for any of the above ,will be entertained after the due date.

Reference

- i) Rosai and Ackerman's Surgical Pathology.
- ii) Modern Surgical Pathology.

Gulshan Yadav, MD
Consultant Pathologist

Report generated at MolQ Laboratory, Gurgaon