

Patient Name Mr. MUNISH BHEL
Age/Sex 33/M
Patient ID 011712030072
Specimen ID MOLQ/B-963/17

Client Name Star Hospital
Client Code MOLQ1255CM
Ref. Doctor

Specimen Received 03/12/2017
Specimen Type Tissue
Collection Date 03/12/2017
Report Date 08/12/2017

SURGICAL PATHOLOGY REPORT

Non specific inflammation , Fistula.

DIAGNOSIS

NON SPECIFIC INFLAMMATION

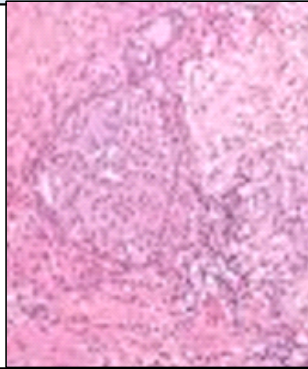

SPECIMEN

Fistula.

GROSS

1) Received 1x1cm two greyish white tissue piece.

Microscopy

1) Section examined shows fibrocollagenous tissue blood vessel adipose cell and inflammatory cell.

Note : All biopsy specimen will be stored for 15 (fifteen)days, block and slides for 5(five) years only from the time of receipt at the laboratory. No request ,for any of the above ,will be entertained after the due date.

Reference

- i) Rosai and Ackerman's Surgical Pathology.
- ii) Modern Surgical Pathology.

A handwritten signature in black ink, appearing to read 'Gulshan', written over a light blue rectangular background.

Gulshan Yadav, MD
Consultant Pathologist

Report generated at MolQ Laboratory, Gurgaon