

Patient Name	Mr. MAHENDER	Client Name	Multispeciality Hospital- Gurgaon	Specimen Received	02/12/2017
Age/Sex	53/M	Client Code	MOLQ1269P	Specimen Type	Tissue
Patient ID	011712020179	Ref. Doctor		Collection Date	02/12/2017
Specimen ID	MOLQ/B-961/17			Report Date	08/12/2017

SURGICAL PATHOLOGY REPORT

Oral cavity.

DIAGNOSIS

**SUGGESTIVE OF (1) BENIGN MESENCHYMAL LESION (HEMANGIOMA)
(2) BENIGN CYSTIC LESION**

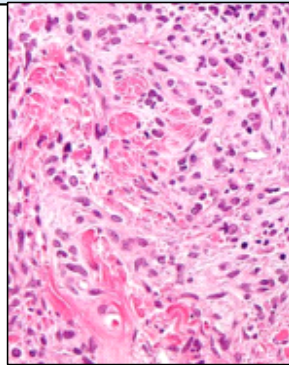

SPECIMEN

Oral cavity.

GROSS

1) Received 1x1cm greyish white tissue piece.

Microscopy

- 1) Section examined shows Squamous lining epithelial having round to oval nucleus.
- 2) Deeper tissue show fibrocollagenous cell with large number of blood vessel and inflammatory cell with calcified areas.
- 3) No granuloma and no malignant cell seen.

Note : All biopsy specimen will be stored for 15 (fifteen) days, block and slides for 5 (five) years only from the time of receipt at the laboratory. No request, for any of the above, will be entertained after the due date.

Reference

- i) Rosai and Ackerman's Surgical Pathology.
- ii) Modern Surgical Pathology.

Gulshan Yadav, MD
Consultant Pathologist

Report generated at MolQ Laboratory, Gurgaon