

Patient Name Mr. HAKUMUDIN
Age/Sex 45/M
Patient ID 011712020143
Specimen ID MOLQ/B-959/17

Client Name Global Diagnostic Center, T
Client Code MolQ1703P
Ref. Doctor

Specimen Received 02/12/2017
Specimen Type Tissue
Collection Date 02/12/2017
Report Date 09/12/2017

SURGICAL PATHOLOGY REPORT

Chronic inflammatory lesion, Testis skin (Scrotum)

DIAGNOSIS

CHRONIC INFLAMMATORY LESION.

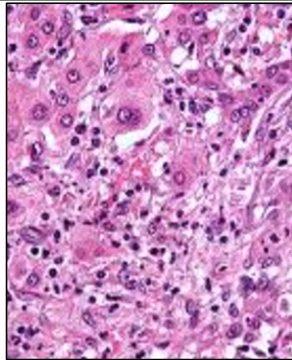

SPECIMEN

Testis skin (Scrotum)

GROSS

1) Received 2x1cm and 1x1cm three tissue piece.

Microscopy

- 1) Section examined shows Squamous lining epithelial fibrocollagenous tissue with large number of inflammatory cell, polymorph, lymphocyte, plasma cell
- 2) No granuloma seen.

Note : All biopsy specimen will be stored for 15 (fifteen)days, block and slides for 5(five) years only from the time of receipt at the laboratory. No request ,for any of the above ,will be entertained after the due date.

Reference

- i) Rosai and Ackerman's Surgical Pathology.
- ii) Modern Surgical Pathology.



Gulshan Yadav, MD
Consultant Pathologist

Report generated at MolQ Laboratory, Gurgaon