

Patient Name	Mr. VINAY PAL	Client Name	Vandana Hospital	Specimen Received	02/12/2017
Age/Sex	50/M			Specimen Type	Tissue
Patient ID	011712020147	Client Code		Collection Date	02/12/2017
Specimen ID	MOLQ/B-960/17	Ref. Doctor		Report Date	07/12/2017

SURGICAL PATHOLOGY REPORT

Cholecystitis with cholelithiasis, Gall bladder.

DIAGNOSIS

CHOLECYSTITIS WITH CHOLELITHIASIS.

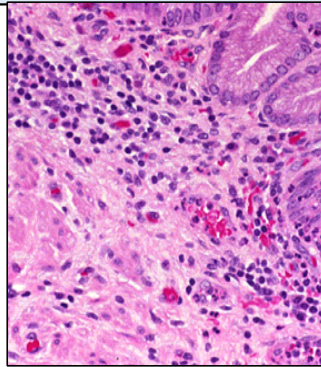

SPECIMEN

Gall bladder.

GROSS

- 1) Received 6x1.8cm long gall bladder.
- 2) Cut section shoe stone.

Microscopy

- 1) Section examined shows ulcerative mucosa and Rokitansky-Aschoff sinuses with lymphocytes within fibrocollagenous tissue.

Note : All biopsy specimen will be stored for 15 (fifteen) days, block and slides for 5 (five) years only from the time of receipt at the laboratory. No request, for any of the above, will be entertained after the due date.

Reference

- i) Rosai and Ackerman's Surgical Pathology.
- ii) Modern Surgical Pathology.

Gulshan Yadav, MD
Consultant Pathologist