

Patient Name	Mrs. SUSHILA W/O MANOJ	Client Name	Bio-Science X Ray Lab	Specimen Received	29/11/2017
Age/Sex	24/F			Specimen Type	Tissue
Patient ID	011711290068	Client Code	MOLQ1139CW	Collection Date	29/11/2017
Specimen ID	MOLQ/B-948/17	Ref. Doctor		Report Date	03/12/2017

SURGICAL PATHOLOGY REPORT

Inflammatory polyp , Nasal polyp

DIAGNOSIS

INFLAMMATORY POLYP.

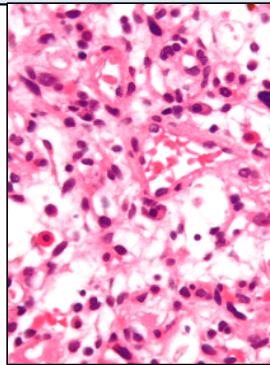

SPECIMEN

Nasal polyp.

GROSS

1) Received multiple greyish white tissue pieces.

Microscopy

- 1) Section examined shows fibrocollagenous tissue, inflammatory cell, cartilage with rbc.
- 2) No granuloma and no malignant cell seen.

Note : All biopsy specimen will be stored for 15 (fifteen)days, block and slides for 5(five) years only from the time of receipt at the laboratory. No request ,for any of the above ,will be entertained after the due date.

Reference

- i) Rosai and Ackerman's Surgical Pathology.
- ii) Modern Surgical Pathology.

Gulshan Yadav, MD
Consultant Pathologist