Patient Name	Mrs. SAVITA	Client Name	Bio-Science X Ray Lab	Specimen Received	25 /11/2017
Age/Sex	30/F			Specimen Type	Tissue
Patient ID	011711250162	Client Code	MOLQ1139CW	Collection Date	25 /11/2017
Specimen ID	MOLQ/B-939/17	Ref. Doctor		Report Date	30 /11/2017

SURGICAL PATHOLOGY REPORT

Product of conception, POC.

DIAGNOSIS

PRODUCT OF CONCEPTION

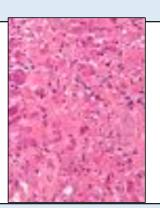

SPECIMEN

POC.

GROSS

1) Received multiple greyish white tissue piece.

Microscopy

1) Section examined shows trophoblastic cell, decidual cell and blood clot.

Note: All biopsy specimen will be stored for 15 (fifteen)days, block and slides for 5(five) years only from the time of receipt at the laboratory. No request ,for any of the above ,will be entertained after the due date.

Reference

- i) Rosai and Ackerman's Surgical Pathology.
- ii) Modern Surgical Pathology.

Report generated at MolQ Laboratory, Gurgaon

Gulshan Yadav, MD Consultant Pathologist