

Patient Name	Mrs. GEETA	Client Name	Navastha Diagnostics	Specimen Received	25/11/2017
Age/Sex	34/F			Specimen Type	Tissue
Patient ID	011711250013	Client Code	MOLQ1049P	Collection Date	25/11/2017
Specimen ID	MOLQ/B-933/17	Ref. Doctor		Report Date	30/11/2017

SURGICAL PATHOLOGY REPORT
Hemorrhagic Cyst, Right ovarian cyst

DIAGNOSIS

HEMORRHAGIC CYST.

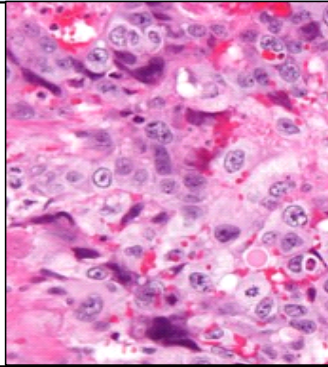

SPECIMEN

Right ovarian cyst.

GROSS

- 1) Received 3x4cm greyish white tissue piece.
- 2) Cut section show blood clot.

Microscopy

- 1) Section examined shows ovarian tissue, fibrocollagenous cell, blood vessel, and rbcs.
- 2) No granuloma and no malignant cell seen.

3) Note : All biopsy specimen will be stored for 15 (fifteen)days, block and slides for 5(five) years only from the time of receipt at the laboratory. No request ,for any of the above ,will be entertained after the due date.

Reference

- i) Rosai and Ackerman's Surgical Pathology.
- ii) Modern Surgical Pathology.

Gulshan Yadav, MD
Consultant Pathologist