

Patient Name Mrs. BABITA
Age/Sex 40/F
Patient ID 011711220208
Specimen ID MOLQ/B-927/17

Client Name Noble Diagnostic, Rohtak
Client Code MolQ1690CM
Ref. Doctor

Specimen Received 22/11/2017
Specimen Type Tissue
Collection Date 22/11/2017
Report Date 28/11/2017

SURGICAL PATHOLOGY REPORT

Leiomyoma, Uterus with cervix.

DIAGNOSIS

LEIOMYOMA

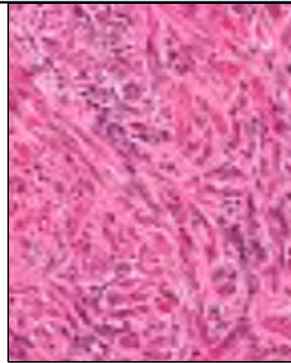

SPECIMEN

Uterus with cervix.

GROSS

- 1) Received 9x5cm long uterus with cervix with bilateral adnexa (tubes only) with 5x3cm fibroid.
- 2) No ovary present .
- 3) Cut section show blood clot in tubes .

Microscopy

- 1) Section examined shows small endometrial gland in proliferative phase.
- 2) Myometrium show muscle bundle.
- 3) Cervix show mononuclear inflammatory cell.
- 4) Fibroid show interlacing muscle bundle.
- 5) Bilateral tubes show rbcs in the lumen.

Note : All biopsy specimen will be stored for 15 (fifteen)days, block and slides for 5(five) years only from the time of receipt at the laboratory. No request ,for any of the above ,will be entertained after the due date.

Reference

- i) Rosai and Ackerman's Surgical Pathology.
- ii) Modern Surgical Pathology.



Gulshan Yadav, MD
Consultant Pathologist

Report generated at MolQ Laboratory, Gurgaon