

**Patient Name** Mrs. RAJAN  
**Age/Sex** 35/F  
**Patient ID** 011711220196  
**Specimen ID** MOLQ/B-924/17

**Client Name** Goyal Ultrasound &  
Diagnostic Center  
**Client Code** MolQ1664P  
**Ref. Doctor**

**Specimen Received** 22/11/2017  
**Specimen Type** Tissue  
**Collection Date** 22/11/2017  
**Report Date** 28/11/2017

## SURGICAL PATHOLOGY REPORT

### Cholecystitis with cholelithiasis , Gall bladder.

#### DIAGNOSIS

**CHOLECYSTITIS WITH CHOLELITHIASIS.**

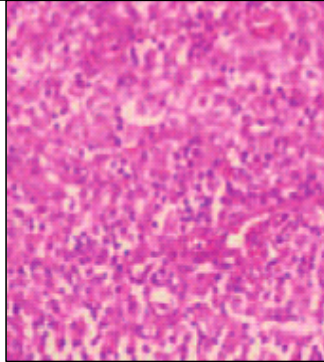

#### SPECIMEN

Gall bladder.

#### GROSS

- 1) Received 7x2.8cm long gall bladder.
- 2) Already cut open show tiny stone

#### Microscopy

- 1) Section examined shows ulcerative mucosa and Rokitansky-Aschoff sinuses with lymphocytes within fibrocollagenous tissue.

- 2) **Note :** All biopsy specimen will be stored for 15 (fifteen) days, block and slides for 5 (five) years only from the time of receipt at the laboratory. No request, for any of the above, will be entertained after the due date.

#### Reference

- i) Rosai and Ackerman's Surgical Pathology.
- ii) Modern Surgical Pathology.



**Gulshan Yadav, MD**  
**Consultant Pathologist**