

Patient Name	Mr. RAM PARKASH	Client Name	Star Hospital	Specimen Received	21/11/2017
Age/Sex	32/M			Specimen Type	Tissue
Patient ID	011711210110	Client Code	MOLQ1255CM	Collection Date	21/11/2017
Specimen ID	MOLQ/B-919/17	Ref. Doctor		Report Date	25/11/2017

SURGICAL PATHOLOGY REPORT

Acute on chronic infective lesion , Axilla.

DIAGNOSIS

ACUTE ON CHRONIC INFECTIVE LESION

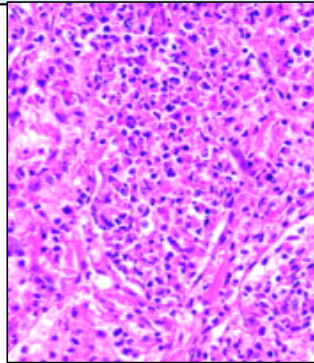

SPECIMEN

Axilla.

GROSS

- 1) Received 3x1.8cm greyish white tissue piece.

Microscopy

- 1) Section examined shows polymorph, pus cell, lymphocyte with necrosis, mature adipose cell, fibrocollagenous tissue.
- 2) No malignant and no granuloma seen.

Note : All biopsy specimen will be stored for 15 (fifteen)days, block and slides for 5(five) years only from the time of receipt at the laboratory. No request ,for any of the above ,will be entertained after the due date.

Reference

- i) Rosai and Ackerman's Surgical Pathology.
- ii) Modern Surgical Pathology.

Gulshan Yadav, MD
Consultant Pathologist