

| | | | | | |
|---------------------|---------------------|--------------------|---------------|--------------------------|------------|
| Patient Name | Mrs. SASHMITA NAYAK | Client Name | Star Hospital | Specimen Received | 20/11/2017 |
| Age/Sex | 36/F | | | Specimen Type | Tissue |
| Patient ID | 011711200164 | Client Code | MOLQ1255CM | Collection Date | 20/11/2017 |
| Specimen ID | MOLQ/B-916/17 | Ref. Doctor | | Report Date | 25/11/2017 |

SURGICAL PATHOLOGY REPORT

Ganglion cyst , Cyst hand.

DIAGNOSIS

GANGLION CYST

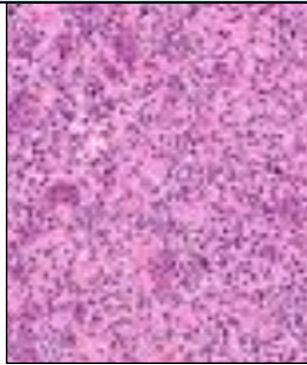

SPECIMEN

Cyst hand.

GROSS

- 1) Received 1x1.8cm cystic tissue piece.

Microscopy

- 1) Section examined shows nerve bundle, fibrocollagenous tissue.
- 2) No granuloma and no malignant cell seen.

Note : All biopsy specimen will be stored for 15 (fifteen)days, block and slides for 5(five) years only from the time of receipt at the laboratory. No request ,for any of the above ,will be entertained after the due date.

Reference

- i) Rosai and Ackerman's Surgical Pathology.
- ii) Modern Surgical Pathology.

Gulshan Yadav, MD
Consultant Pathologist

Report generated at MolQ Laboratory, Gurgaon