

**Patient Name** Mr. INDERJEET  
**Age/Sex** 29/M  
**Patient ID** 011711180027  
**Specimen ID** MOLQ/B-903/17

**Client Name** Vedic Hospital  
**Client Code** MOLQ1492CM  
**Ref. Doctor**

**Specimen Received** 17/11/2017  
**Specimen Type** Tissue  
**Collection Date** 17/11/2017  
**Report Date** 24/11/2017

## SURGICAL PATHOLOGY REPORT

Sebaceous cyst , Infra orbital cyst.

### DIAGNOSIS

**SEBACEOUS CYST.**

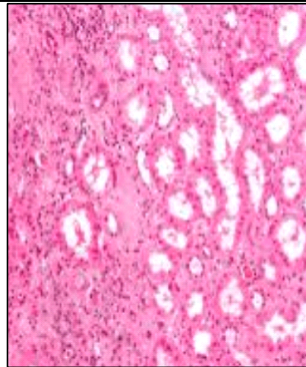

### SPECIMEN

Infra orbital cyst.

### GROSS

1) Received multiple greyish white tissue piece.

### Microscopy

- 1) Section examined shows fibrocollagenous tissue, keratin flakes.
- 2) No malignant and no granuloma seen.

**Note :** All biopsy specimen will be stored for 15 (fifteen) days, block and slides for 5 (five) years only from the time of receipt at the laboratory. No request, for any of the above, will be entertained after the due date.

### Reference

- i) Rosai and Ackerman's Surgical Pathology.
- ii) Modern Surgical Pathology.



**Gulshan Yadav, MD**  
**Consultant Pathologist**

*Report generated at MolQ Laboratory, Gurgaon*