

Patient Name Mrs. USHA
Age/Sex 44/F
Patient ID 011711140256
Specimen ID MOLQ/B-885/17

Client Name Noble Diagnostic, Rohtak
Client Code MolQ1690CM
Ref. Doctor

Specimen Received 14/11/2017
Specimen Type Tissue
Collection Date 14/11/2017
Report Date 24/11/2017

SURGICAL PATHOLOGY REPORT

Right tonsil.

DIAGNOSIS

TONSILLITIS.

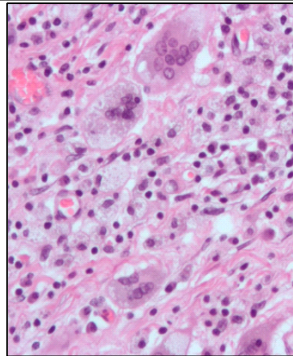

SPECIMEN

Right tonsil.

GROSS

- 1) Received 4x2cm greyish white tissue piece.

Microscopy

- 1) Section examined shows Squamous lining epithelial cell with lymphoid follicles having lymphocytes and centrocytes.
- 2) No malignant and no granuloma seen.

Note : All biopsy specimen will be stored for 15 (fifteen)days, block and slides for 5(five) years only from the time of receipt at the laboratory. No request ,for any of the above ,will be entertained after the due date.

Reference

- i) Rosai and Ackerman's Surgical Pathology.
- ii) Modern Surgical Pathology.

A handwritten signature in black ink, appearing to read 'Gulshan'.

Gulshan Yadav, MD
Consultant Pathologist

Report generated at MolQ Laboratory, Gurgaon