

Patient Name	Mr. R P GUPTA	Client Name	Lifeaid Wellness Centre	Specimen Received	17/11/2017
Age/Sex	79/M			Specimen Type	Tissue
Patient ID	011711170091	Client Code	MOLQ1476CM	Collection Date	17/11/2017
Specimen ID	MOLQ/B-894/17	Ref. Doctor		Report Date	23/11/2017

SURGICAL PATHOLOGY REPORT

Benign prostate hyperplasia , T.U.R.P.

DIAGNOSIS

BENIGN PROSTATE HYPERPLASIA.

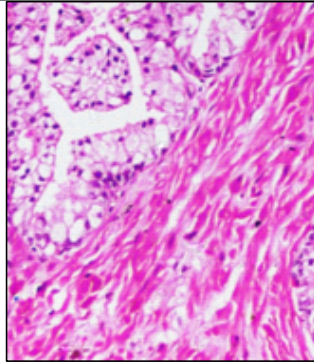

SPECIMEN

T.U.R.P

GROSS

- 1) Received multiple greyish white tissue piece.
- 2) Measuring 6x4.2cm

Microscopy

- 1) Section examined shows bilayered prostatic glands with columnar lining epithelium and with small round to oval nucleus surrounded by large number of fibro collagenous tissue and mononuclear inflammatory cells.

Note : All biopsy specimen will be stored for 15 (fifteen)days, block and slides for 5(five) years only from the time of receipt at the laboratory. No request ,for any of the above ,will be entertained after the due date.

Reference

- i) Rosai and Ackerman's Surgical Pathology.
- ii) Modern Surgical Pathology.

Gulshan Yadav, MD
Consultant Pathologist

Report generated at MolQ Laboratory, Gurgaon