

| | | | | | |
|---------------------|-----------------------------|--------------------|---------------|--------------------------|-------------------|
| Patient Name | Mr. SANJEEV KR YADAV | Client Name | Star Hospital | Specimen Received | 14/11/2017 |
| Age/Sex | 38/M | | | Specimen Type | Tissue |
| Patient ID | 011711140184 | Client Code | MOLQ1255CM | Collection Date | 14/11/2017 |
| Specimen ID | MOLQ/B-878/17 | Ref. Doctor | | Report Date | 22/11/2017 |

SURGICAL PATHOLOGY REPORT

Hydrocele sac.

DIAGNOSIS

HYDROCELE SAC.

ADVICE: KINDLY INVESTIGATE FOR PRIMARY.

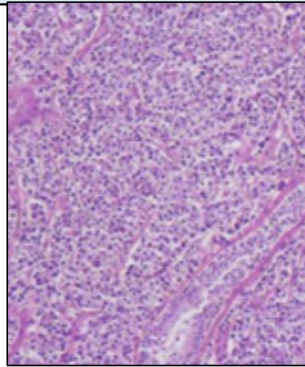

SPECIMEN

Hydrocele sac.

GROSS

- 1) Received autolyzed tissue 4x7.2cm greyish white tissue piece already cut open.

Microscopy

- 1) Section examined shows fibrocollagenous tissue, blood vessel.
- 2) No malignant and no granuloma seen.

Note : All biopsy specimen will be stored for 15 (fifteen)days, block and slides for 5(five) years only from the time of receipt at the laboratory. No request ,for any of the above ,will be entertained after the due date.

Reference

- i) Rosai and Ackerman's Surgical Pathology.
- ii) Modern Surgical Pathology.

Gulshan Yadav, MD
Consultant Pathologist

Report generated at MolQ Laboratory, Gurgaon