

Patient Name	Mr. RAJESH MOHANTY	Client Name	Star Hospital	Specimen Received	07/11/2017
Age/Sex	30/M	Client Code	MOLQ1255CM	Specimen Type	Tissue
Patient ID	011711070117	Ref. Doctor		Collection Date	07/11/2017
Specimen ID	MOLQ/B-858/17			Report Date	15/11/2017

SURGICAL PATHOLOGY REPORT

Lipoma , Lipoma

DIAGNOSIS

LIPOMA.

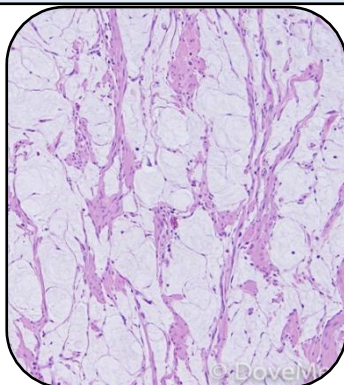

SPECIMEN

Lipoma.

GROSS

- 1) Received 2x2.3cm yellowish tissue piece.

Microscopy

- 1) Section examined shows mature adipose cell and fibrocollagenous tissue.
- 2) No granuloma and no malignant cell seen.

Note : All biopsy specimen will be stored for 15 (fifteen)days, block and slides for 5(five) years only from the time of receipt at the laboratory. No request ,for any of the above ,will be entertained after the due date.

Reference

- i) Rosai and Ackerman's Surgical Pathology.
- ii) Modern Surgical Pathology.

A handwritten signature in black ink, appearing to read 'Gulshan', written over a white rectangular background.

Gulshan Yadav, MD
Consultant Pathologist