

Patient Name	Mr. SANTOSH	Client Name	North Delhi Diagnostic	Specimen Received	05/11/17
Age/Sex	46/M	Client Code	MOLQ1219P	Specimen Type	Tissue
Patient ID	011711050159	Ref. Doctor		Collection Date	05/11/17
Specimen ID	MOLQ/B-853/17			Report Date	09/11/17

SURGICAL PATHOLOGY REPORT

Simple hyperplasia without atypia , Endometrium.

DIAGNOSIS

SIMPLE HYPERPLASIA WITHOUT ATYPIA.

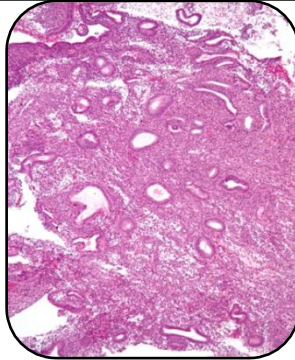

SPECIMEN:

Endometrium.

GROSS:

1) Received multiple greyish white tissue pieces.

Microscopy

- 1) Section examined shows small endometrial gland with dilated gland having round to oval cell.
- 2) Stroma show mononuclear inflammatory cell.
- 3) No granuloma and no malignant cell seen.

Note : All biopsy specimen will be stored for 15 (fifteen) days, block and slides for 5 (five) years only from the time of receipt at the laboratory. No request ,for any of the above ,will be entertained after the due date.

Reference

- i) Rosai and Ackerman's Surgical Pathology.
- ii) Modern Surgical Pathology.

A handwritten signature in black ink, appearing to read 'Gulshan'.

Gulshan Yadav, MD
Consultant Pathologist

Report generated at MolQ Laboratory, Gurgaon