

<b>Patient Name</b>	Ms. GUDIA	<b>Client Name</b>	North Delhi Diagnostic	<b>Specimen Received</b>	03/11/17
<b>Age/Sex</b>	22/F	<b>Client Code</b>	MOLQ1219P	<b>Specimen Type</b>	Tissue
<b>Patient ID</b>	011711030081	<b>Ref. Doctor</b>		<b>Collection Date</b>	03/11/17
<b>Specimen ID</b>	MOLQ/B-847/17			<b>Report Date</b>	08/11/17

## SURGICAL PATHOLOGY REPORT

### Haemangioma , Upper lip.

#### DIAGNOSIS

**HAEMANGIOMA.**

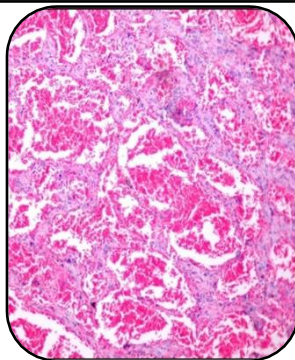

#### SPECIMEN:

Upper lip.

#### GROSS:

- 1) Received multiple greyish white tissue piece 2x2cm and 1x1cm.

#### Microscopy

- 1) Section examined shows squamous lining epithelial cell having round nucleus .
- 2) Deeper tissue show fibrocogulous cell and blood vessel.

**Note :** All biopsy specimen will be stored for 15 (fifteen)days, block and slides for 5(five) years only from the time of receipt at the laboratory. No request ,for any of the above ,will be entertained after the due date.

#### Reference

- i) Rosai and Ackerman's Surgical Pathology.
- ii) Modern Surgical Pathology.

**Gulshan Yadav, MD**  
Consultant Pathologist

Report generated at MolQ Laboratory, Gurgaon