

Patient Name	Mrs. RADHA	Client Name	Navastha Diagnostics	Specimen Received	23/10/2017
Age/Sex	22/F	Client Code	MOLQ1049P	Specimen Type	Tissue
Patient ID	011710230051	Ref. Doctor		Collection Date	23/10/2017
Specimen ID	MOLQ/B-818/17			Report Date	28/10/2017

SURGICAL PATHOLOGY REPORT

Benign adnexal tumor, Axillary swelling

DIAGNOSIS

BENIGN ADNEXAL TUMOR.

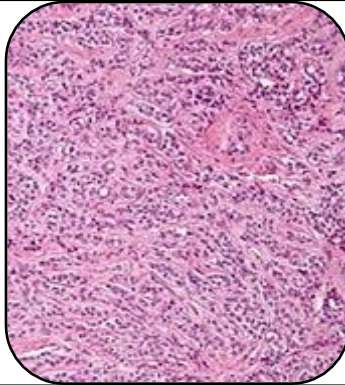

SPECIMEN

Axillary swelling

GROSS

1) Received 2x3cm greyish white tissue piece.

Microscopy

- 1) Section examined shows cells having round to vacicular nucleus with inflammatory cells .
- 2) No granuloma seen .

Note : All biopsy specimen will be stored for 15 (fifteen)days, block and slides for 5(five) years only from the time of receipt at the laboratory. No request ,for any of the above ,will be entertained after the due date.

Reference

- i) Rosai and Ackerman's Surgical Pathology.
- ii) Modern Surgical Pathology.

Gulshan Yadav, MD
Consultant Pathologist