

Patient Name	Mrs. KAMLESH	Client Name	Lalita Memorial	Specimen Received	23/10/2017
Age/Sex	55/F		Hospital Pvt. Ltd. (Rewari)	Specimen Type	Tissue
Patient ID	011710220183	Client Code	MolQ1652P	Collection Date	23/10/2017
Specimen ID	MOLQ/B-817/17	Ref. Doctor		Report Date	28/10/2017

SURGICAL PATHOLOGY REPORT

Leiomyoma with endometrium polyp , Uterus with cervix

DIAGNOSIS

LEIOMYOMA WITH ENDOMETRIUM POLYP.

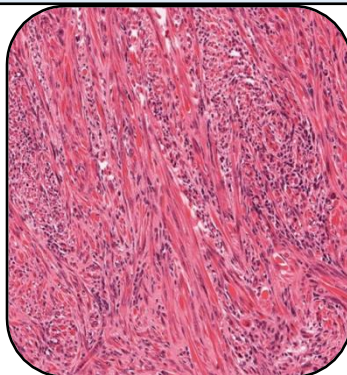

SPECIMEN

Uterus with cervix

GROSS

- 1) Received 10x7.8cm long uterus with cervix .
- 2) Already cut open 4x4cm fibroid with 1x2cm polyp obliterating endometrial cavity .

Microscopy

- 1) Section examined shows interlacing muscle bundle .
- 2) Poly show endometrial gland .
- 3) Cervix show mononuclear inflammatory cell .

Note : All biopsy specimen will be stored for 15 (fifteen)days, block and slides for 5(five) years only from the time of receipt at the laboratory. No request ,for any of the above ,will be entertained after the due date.

Reference

- i) Rosai and Ackerman's Surgical Pathology.
- ii) Modern Surgical Pathology.

Gulshan Yadav, MD
Consultant Pathologist