

Patient Name	Mrs. ARCHANA YADAV	Client Name	Cygnus SuperSpeciality Hospital, Rewari	Specimen Received	22/10/2017
Age/Sex	49/F	Client Code	MolQ1687CM	Specimen Type	Tissue
Patient ID	011710220006	Ref. Doctor		Collection Date	22/10/2017
Specimen ID	MOLQ/B-816/17			Report Date	27/10/2017

SURGICAL PATHOLOGY REPORT

Endocervical polyp , Cervical polyp

DIAGNOSIS

ENDOCERVICAL POLYP .

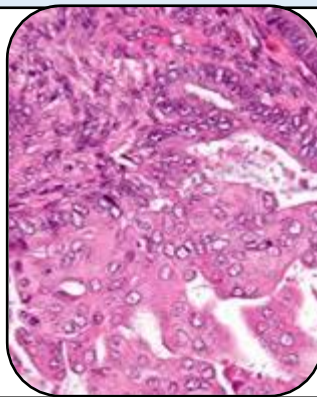

SPECIMEN

Cervical polyp

GROSS

1) Received 4x3.8cm long greyish white tissue piece .

Microscopy

1) Section examined shows endocervical cell , blood vessel and fibrocollagenous tissue .

Note : All biopsy specimen will be stored for 15 (fifteen)days, block and slides for 5(five) years only from the time of receipt at the laboratory. No request ,for any of the above ,will be entertained after the due date.

Reference

- i) Rosai and Ackerman's Surgical Pathology.
- ii) Modern Surgical Pathology.

Gulshan Yadav, MD
Consultant Pathologist