

Patient Name	MR. SIDDHARTH SURI	Client Name	Lifeaid Wellness Centre	Specimen Received	14/10/2017
Age/Sex	30 YRS/M	Client Code	MOLQ1476CM	Specimen Type	Tissue
Patient ID	011710140009	Ref. Doctor		Collection Date	14/10/2017
Specimen ID	MOLQ/B-802/17			Report Date	17/10/2017

SURGICAL PATHOLOGY REPORT

FIBROLIPOMA , Left hand elbow lump

DIAGNOSIS

FIBROLIPOMA

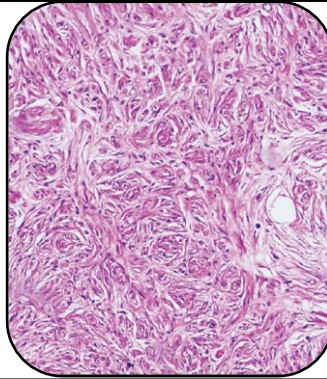

SPECIMEN

Left hand elbow lump

GROSS

1) Received 1x1cm greyish white tissue piece.

Microscopy

- 1) Section examined shows mature adipose cell with fibrocollagenous tissue , blood vessel , muscle bundle.
- 2) No granuloma and no malignant cell seen .

Note : All biopsy specimen will be stored for 15 (fifteen)days, block and slides for 5(five) years only from the time of receipt at the laboratory. No request ,for any of the above ,will be entertained after the due date.

Reference

- i) Rosai and Ackerman's Surgical Pathology.
- ii) Modern Surgical Pathology.

Gulshan Yadav, MD
Consultant Pathologist