

Patient Name	Mr. KRISHAN KUMAR	Client Name	Star Hospital	Specimen Received	20/10/2017
Age/Sex	22/M	Client Code	MOLQ1255CM	Specimen Type	Tissue
Patient ID	011710200131	Ref. Doctor		Collection Date	20/10/2017
Specimen ID	MOLQ/B-815/17			Report Date	24/10/2017

SURGICAL PATHOLOGY REPORT

Acute appendicitis , Appendix

DIAGNOSIS

ACUTE APPENDICITIS

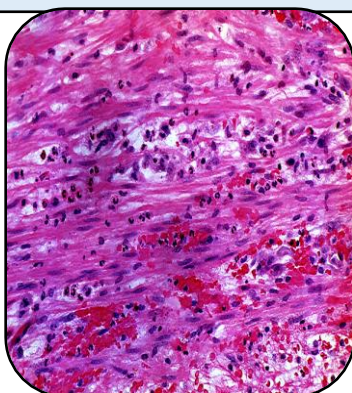

SPECIMEN

Appendix

GROSS

- 1) Received 6.1cm long appendix .
- 2) Cut section show fecolith .

Microscopy

- 1) Section examined shows lymphoid follicles with ulcerative mucosa .
- 2) Deeper tissue shows inflammatory infiltrate .

Note : All biopsy specimen will be stored for 15 (fifteen)days, block and slides for 5(five) years only from the time of receipt at the laboratory. No request ,for any of the above ,will be entertained after the due date.

Reference

- i) Rosai and Ackerman's Surgical Pathology.
- ii) Modern Surgical Pathology.

Gulshan Yadav, MD
Consultant Pathologist