

Patient Name	MR. SARDAR BANSAL	Client Name	Lifeaid Wellness Centre	Specimen Received	11/10/2017
Age/Sex	38/M			Specimen Type	Tissue
Patient ID	011710110012	Client Code	MOLQ1476CM	Collection Date	11/10/2017
Specimen ID	MOLQ/B-792/17	Ref. Doctor		Report Date	17/10/2017

SURGICAL PATHOLOGY REPORT

Non specific inflammation , Sebaceous cysts

DIAGNOSIS

NON SPECIFIC INFLAMMATION

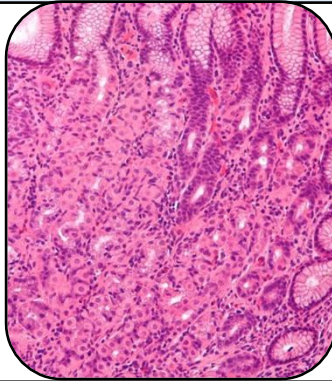

SPECIMEN

Sebaceous cysts

GROSS

- 1) Received 4x1.2cm long greyish white tissue piece with skin .

Microscopy

- 1) Section examined shows Squamous lining epithelium with fibrocolagenous tissue blood vessel and mononuclear inflammatory cell .
- 2) No granuloma and no malignant cell seen.

Note : All biopsy specimen will be stored for 15 (fifteen)days, block and slides for 5(five) years only from the time of receipt at the laboratory. No request ,for any of the above ,will be entertained after the due date.

Reference

- i) Rosai and Ackerman's Surgical Pathology.
- ii) Modern Surgical Pathology.

Gulshan Yadav, MD
Consultant Pathologist