

Patient Name	MRS.KHUSBHU	Client Name	Accurate Path (Agra)	Specimen Received	10/10/17
Age/Sex	24/F	Client Code		Specimen Type	Tissue
Patient ID	011710100337	Ref. Doctor	DR JYOTI GUPTA JI	Collection Date	10/10/17
Specimen ID	MOLQ/B-789/17			Report Date	17/10/17

SURGICAL PATHOLOGY REPORT

vesicular mole

DIAGNOSIS

VESICULAR MOLE

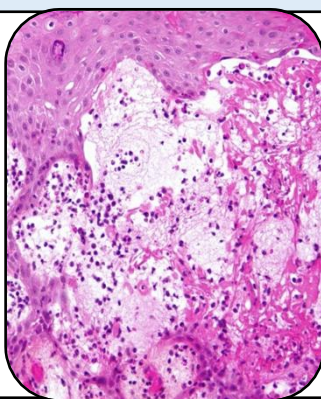

GROSS

- Received 4x5cm greyish white tissue pieces fluid field .

SPECIMEN

VESICULAR MOLE

Microscopy

- Section examined shows trophoblastic cell with hydropic change blood clot.

Note : All biopsy specimen will be stored for 15 (fifteen)days, block and slides for 5(five) years only from the time of receipt at the laboratory. No request ,for any of the above ,will be entertained after the due date.

Reference

- Rosai and Ackerman's Surgical Pathology.
- Modern Surgical Pathology.

Gulshan Yadav, MD
Consultant Pathologist