

Patient Name	Mrs. MEENA	Client Name	Arora Lab Ultrasound	Specimen Received	09/10/17
Age/Sex	47/F	Client Name	(Sohna)	Specimen Type	Tissue
Patient ID	011710090197	Client Code		Collection Date	09/10/17
Specimen ID	MOLQ/B-784/17	Ref. Doctor		Report Date	13/10/17

SURGICAL PATHOLOGY REPORT

Simple hyperplasia without Atypia , Endometrial

DIAGNOSIS

SIMPLE HYPERPLASIA WITHOUT ATYPIA.

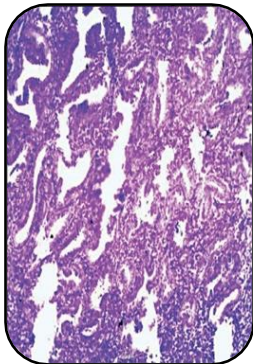

SPECIMEN

Endometrial

GROSS

1) Received 1x1cm multiple greyish white tissue piece.

Microscopy

- 1) Section examined shows small endometrial glands with cystically dilated glands .
- 2) No granuloma and no malignant cell seen.

Note : All biopsy specimen will be stored for 15 (fifteen)days, block and slides for 5(five) years only from the time of receipt at the laboratory. No request ,for any of the above ,will be entertained after the due date.

Reference

- i) Rosai and Ackerman's Surgical Pathology.
- ii) Modern Surgical Pathology.

Gulshan Yadav, MD
Consultant Pathologist