

<b>Patient Name</b>	MASTER. PIYUSH	<b>Client Name</b>	Shree Bala Ji Path Lab	<b>Specimen Received</b>	06/10/17
<b>Age/Sex</b>	13/M	<b>Client Code</b>	MOLQ1079P	<b>Specimen Type</b>	Tissue
<b>Patient ID</b>	011710060134			<b>Collection Date</b>	06/10/17
<b>Specimen ID</b>	MOLQ/B-775/17	<b>Ref. Doctor</b>		<b>Report Date</b>	11/10/17

## SURGICAL PATHOLOGY REPORT

### Inflammatory bowel (Non specific), Bowel , Lymphnode

#### DIAGNOSIS

**INFLAMMATORY BOWEL (NON SPECIFIC)**

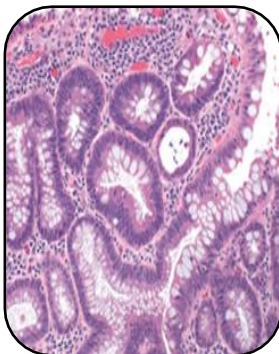

#### SPECIMEN

- (1)Bowel
- (2) Lymphnode

#### GROSS

- 1) 20cm long bowel
- 2) 1x1cm greyish white tissue piece

#### Microscopy

- 1) Section from proximal bowel shows mucosal lining epithelium with villi having columnar cells with round to oval nucleus.
- 2) Submucosa shows glands with inflammatory cells, (Lymphocytes, eosinophil).
- 3) Section from distal bowel shows villi having columnar cells with round to oval nucleus .
- 4) Submucosa shows glands with inflammatory cells.
- 5) Mid bowel shows villi having columnar cells with round to oval nucleus .
- 6) Submucosa shows glands with inflammatory cells (Mononuclear).
- 7) No granuloma and No malignant cell seen.

**Lymphnode:** Section from the Lymphnode shows lymphoid follicles with lymphocytes and centrocytes.

**Note :** All biopsy specimen will be stored for 15 (fifteen)days, block and slides for 5(five) years only from the time of receipt at the laboratory. No request ,for any of the above ,will be entertained after the due date.

#### Reference

- i) Rosai and Ackerman's Surgical Pathology.
- ii) Modern Surgical Pathology.

**Gulshan Yadav, MD**  
**Consultant Pathologist**