

Patient Name	Mr. BHANU PRATAP	Client Name	Gobind Hospital	Specimen Received	04/10/17
Age/Sex	39/M	Client Code	MOLQ1232P	Specimen Type	Tissue
Patient ID	011710040283	Ref. Doctor		Collection Date	04/10/17
Specimen ID	MOLQ/B-770/17			Report Date	09/10/17

SURGICAL PATHOLOGY REPORT

Cholecystitis with Cholelithiasis, Gall Bladder

DIAGNOSIS

CHOLECYSTITIS WITH CHOLELITHIASIS.

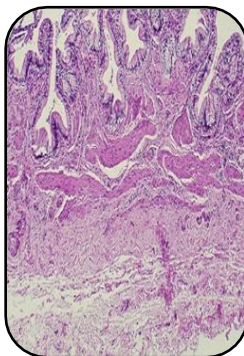

SPECIMEN

Gall Bladder

GROSS

1) Received 7x2.9cm long gall bladder with multiple stones.

Microscopy

1) Section examined shows ulcerative mucosa and Rokitansky-Aschoff sinuses with lymphocytes within fibrocollagenous tissue.

Note : All biopsy specimen will be stored for 15 (fifteen) days, block and slides for 5 (five) years only from the time of receipt at the laboratory. No request, for any of the above, will be entertained after the due date.

Reference

- i) Rosai and Ackerman's Surgical Pathology.
- ii) Modern Surgical Pathology.

Gulshan Yadav, MD
Consultant Pathologist