

Patient Name	Mrs. DEEPIKA	Client Name	Star Hospital	Specimen Received	04/10/17
Age/Sex	43/F			Specimen Type	Tissue
Patient ID	011710040239	Client Code	MOLQ1255CM	Collection Date	04/10/17
Specimen ID	MOLQ/B-769/17	Ref. Doctor		Report Date	09/10/17

SURGICAL PATHOLOGY REPORT

Simple hyperplasia without Atypia , Endometrium Biopsy

DIAGNOSIS

SIMPLE HYPERPLASIA WITHOUT ATYPIA.

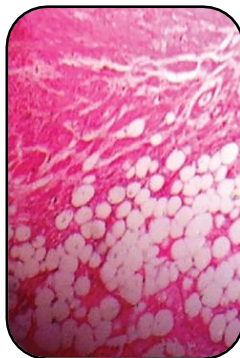

SPECIMEN

Endometrium Biopsy.

GROSS

1) Received multiple greyish white tissue pieces.

Microscopy

1) Section examined shows cystically dilated endometrial glands with small round to oval nucleus with mononuclear Stroma.

Note : All biopsy specimen will be stored for 15 (fifteen)days, block and slides for 5(five) years only from the time of receipt at the laboratory. No request ,for any of the above ,will be entertained after the due date.

Reference

- i) Rosai and Ackerman's Surgical Pathology.
- ii) Modern Surgical Pathology.

Gulshan Yadav, MD
Consultant Pathologist

Report generated at MolQ Laboratory, Gurgaon