

Patient Name	Mrs. KAILASHI DEVI	Client Name	Civil Hospital-P	Specimen Received	29/09/17
Age/Sex	42/F	Client Code	MolQ1681P	Specimen Type	Tissue
Patient ID	011709290095	Ref. Doctor		Collection Date	29/09/17
Specimen ID	MOLQ/B-756/17			Report Date	03/10/17

SURGICAL PATHOLOGY REPORT

Acute Appendicitis , Appendix.

DIAGNOSIS

ACUTE APPENDICITIS.

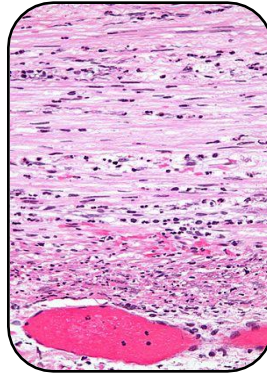

SPECIMEN

Appendix.

GROSS

1) Received 6x0.5cm greyish white tubular tissue piece.

Microscopy

- 1) Section examined shows Muscularis mucosa with inflammatory cells.
- 2) No granuloma and no malignant cells seen.

Note : All biopsy specimen will be stored for 15 (fifteen)days, block and slides for 5(five) years only from the time of receipt at the laboratory. No request ,for any of the above ,will be entertained after the due date.

Reference

- i) Rosai and Ackerman's Surgical Pathology.
- ii) Modern Surgical Pathology.

Gulshan Yadav, MD
Consultant Pathologist

Report generated at MolQ Laboratory, Gurgaon