

Patient Name	MR. SALIM	Client Name	Arban Hospital	Specimen Received	23/09/17
Age/Sex	25/M	Client Code	MolQ1684P	Specimen Type	Tissue
Patient ID	011709230138	Ref. Doctor		Collection Date	23/09/17
Specimen ID	MOLQ/B-742/17			Report Date	26/09/17

SURGICAL PATHOLOGY REPORT

Acute Appendicitis , Appendix

DIAGNOSIS

ACUTE APPENDICITIS

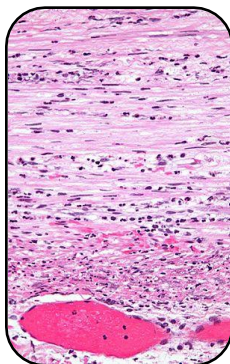

SPECIMEN

Appendix

GROSS

- 1) Received 5x1.9cm greyish white tissue piece .
- 2) Cut section shows fecolith .

Microscopy

- 1) Section examined shows lymphoid follicles with ulcerative mucosa .
- 2) Deeper tissue shows inflammatory infiltrate .

Note : All biopsy specimen will be stored for 15 (fifteen)days, block and slides for 5(five) years only from the time of receipt at the laboratory. No request ,for any of the above ,will be entertained after the due date.

Reference

- i) Rosai and Ackerman's Surgical Pathology.
- ii) Modern Surgical Pathology.

Gulshan Yadav, MD
Consultant Pathologist

Report generated at MolQ Laboratory, Gurgaon