

Patient Name Mrs. GUDIYA
Age/Sex 24/F
Patient ID 011709230077
Specimen ID MOLQ/B-740/17

Client Name Apex Citi Hospital
Client Code MolQ1580P
Ref. Doctor

Specimen Received 23/09/17
Specimen Type Tissue
Collection Date 23/09/17
Report Date 26/09/17

SURGICAL PATHOLOGY REPORT

Right Fallopian Tube confirmed and unremarkable , Right Fallopian Tube

DIAGNOSIS

RIGHT FALLOPIAN TUBE CONFIRMED AND UNREMARKABLE.

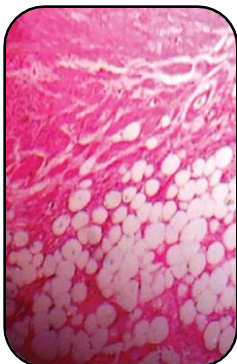

SPECIMEN

Right Fallopian tube.

GROSS

1) Received 1x0.5cm greyish white tubular tissue piece.

Microscopy

1) Section examined shows tubal lining epithelium with fibrocollagenous tissue.

Note : All biopsy specimen will be stored for 15 (fifteen)days, block and slides for 5(five) years only from the time of receipt at the laboratory. No request ,for any of the above ,will be entertained after the due date.

Reference

- i) Rosai and Ackerman's Surgical Pathology.
- ii) Modern Surgical Pathology.



Gulshan Yadav, MD
Consultant Pathologist

Report generated at MolQ Laboratory, Gurgaon