

<b>Patient Name</b>	Mrs. MEENA W/O HITESH	<b>Client Name</b>	Lalita Memorial Hospital Pvt. Ltd. (Rewari)	<b>Specimen Received</b>	22/09/17
<b>Age/Sex</b>	25/F	<b>Client Code</b>	MolQ1652P	<b>Specimen Type</b>	Tissue
<b>Patient ID</b>	011709220191	<b>Ref. Doctor</b>		<b>Collection Date</b>	22/09/17
<b>Specimen ID</b>	MOLQ/B-739/17			<b>Report Date</b>	26/09/17

## SURGICAL PATHOLOGY REPORT

### Vesicular mole, Product of conception

#### DIAGNOSIS

**VESICULAR MOLE**

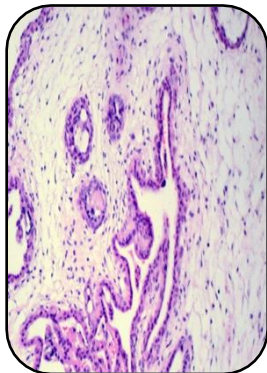

#### SPECIMEN

Product of conception

#### GROSS

1) Received multiple greyish white tissue piece.

#### Microscopy

1) Section examined shows trophoblastic cells with hydropic changes blood clot and decidual cells.

**Note :** All biopsy specimen will be stored for 15 (fifteen)days, block and slides for 5(five) years only from the time of receipt at the laboratory. No request ,for any of the above ,will be entertained after the due date.

#### Reference

- i) Rosai and Ackerman's Surgical Pathology.
- ii) Modern Surgical Pathology.

**Gulshan Yadav, MD**  
Consultant Pathologist

Report generated at MolQ Laboratory, Gurgaon